

第34回日本頭蓋底外科学会

症例 1

【症例】 52y Male

CC: 歩行障害

PI: 20歳の時に統合失調症と診断されている。

4年前からの歩行障害、徐々に進行し、介助が必要となっていた。

他院で脳腫瘍の指摘を受けたが放置。

JCS II-10 意識障害、嚥下障害が出現し、当院紹介





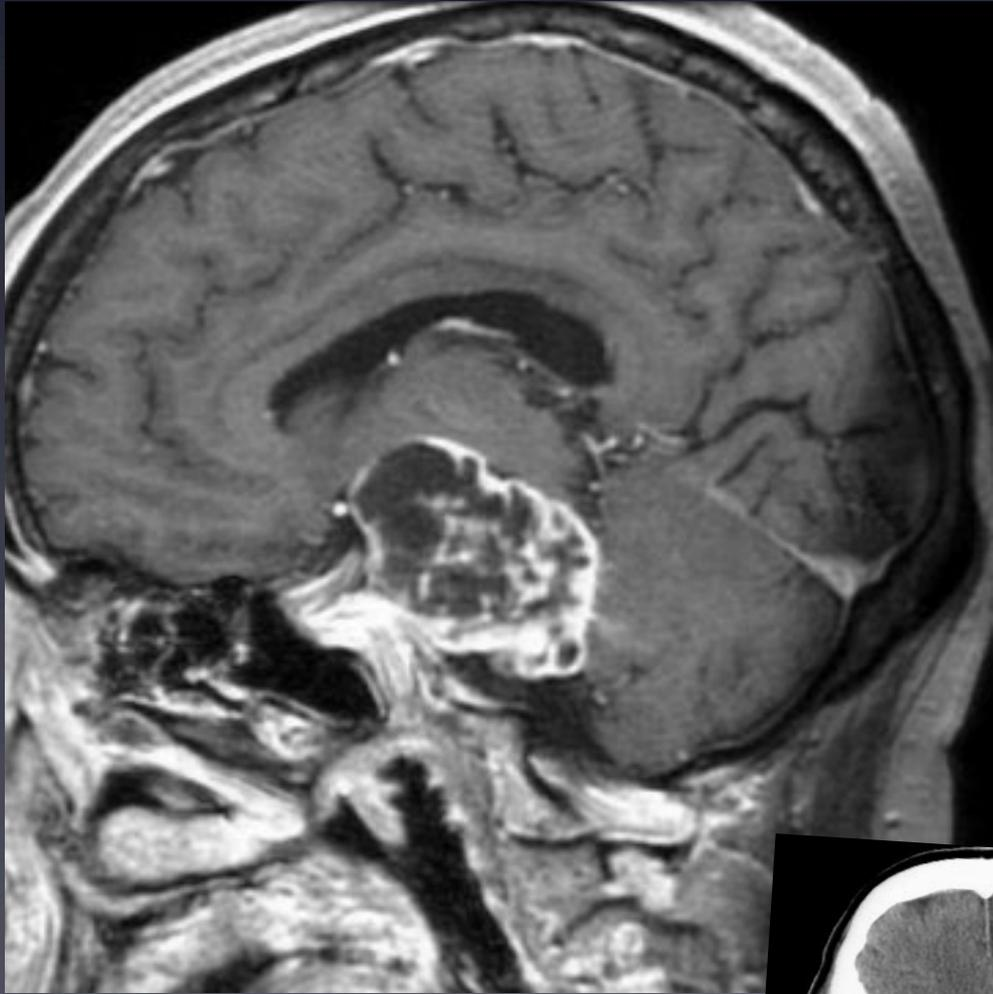

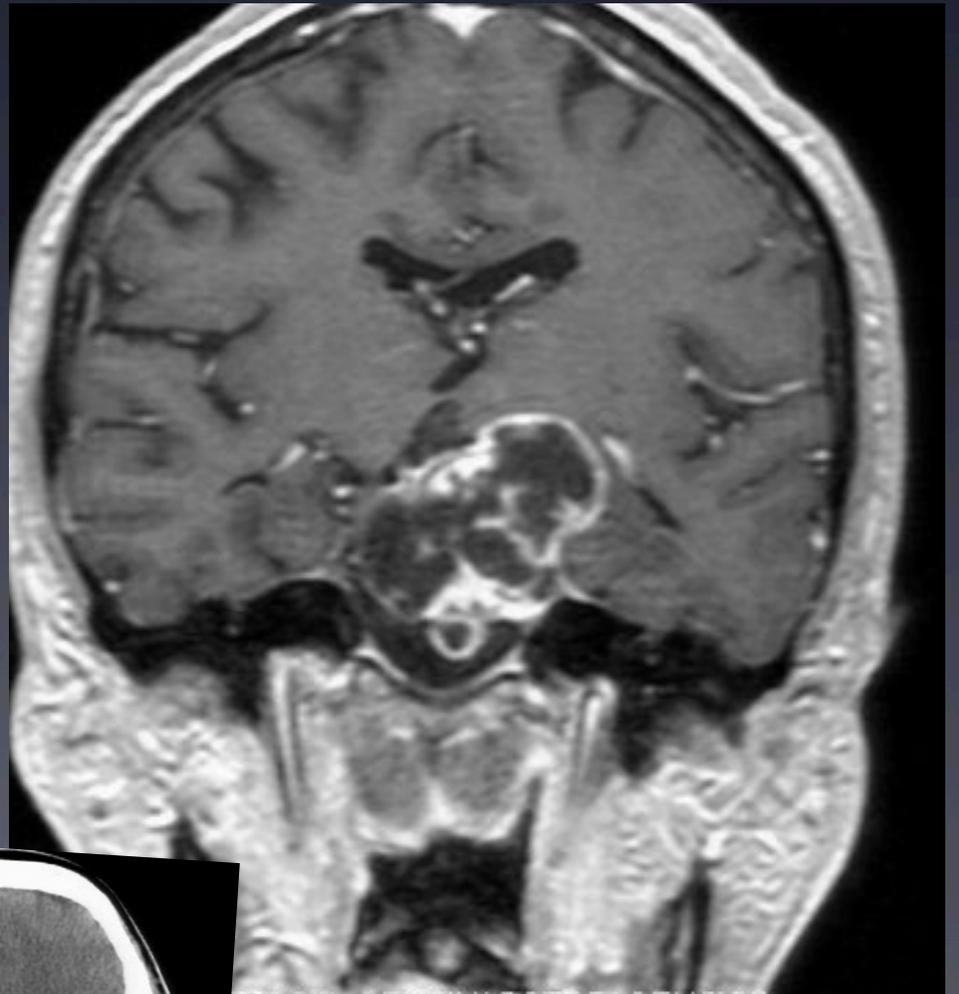

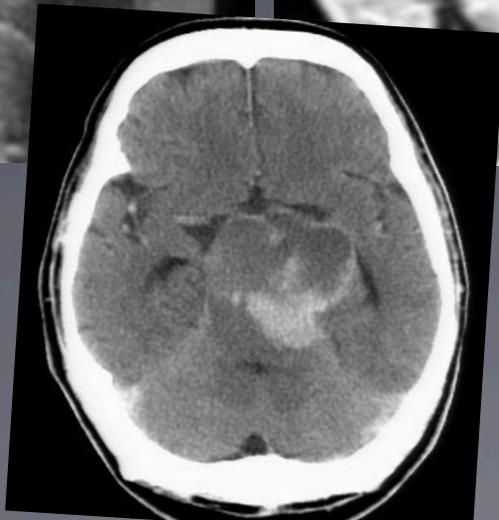

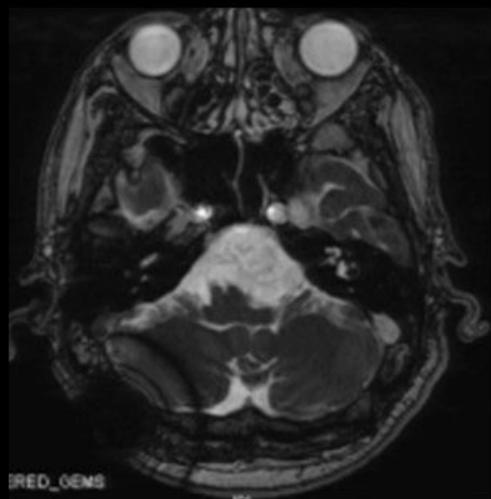

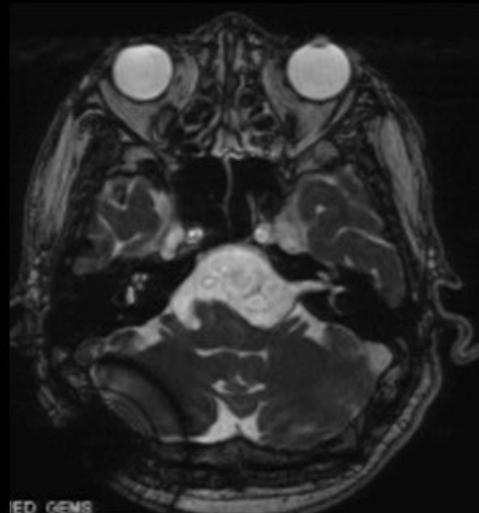

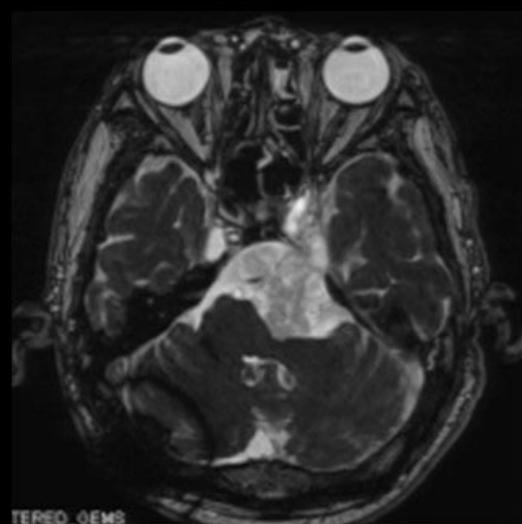

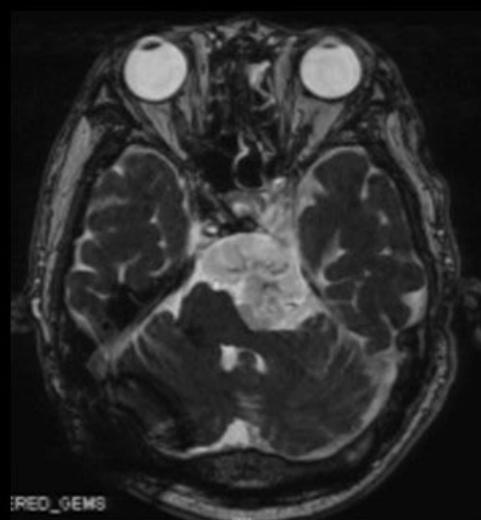

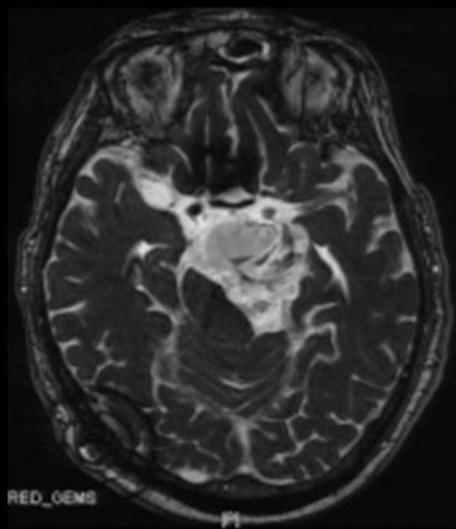

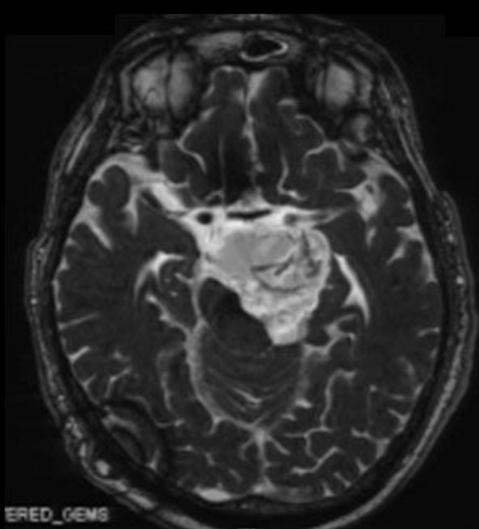

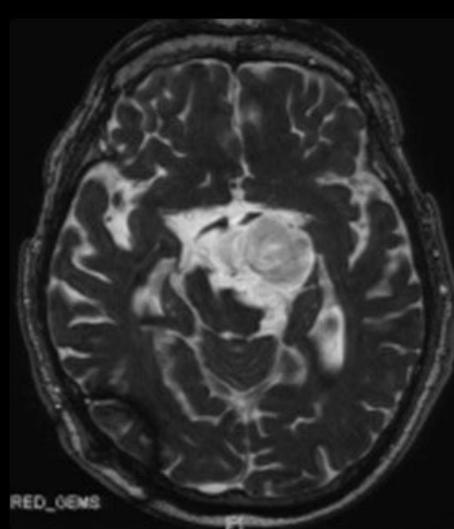

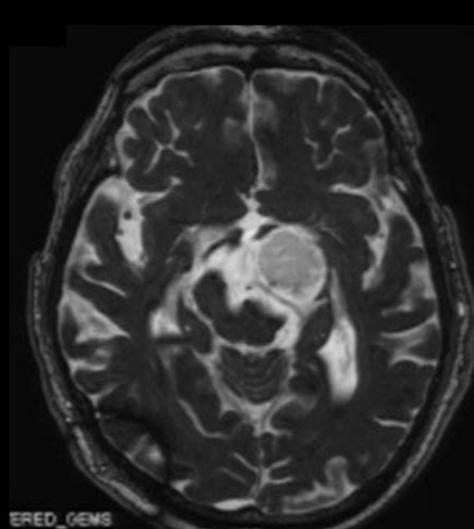

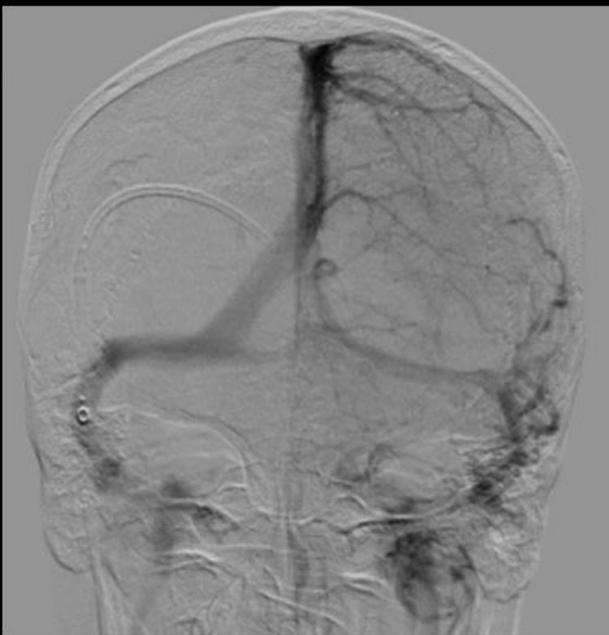

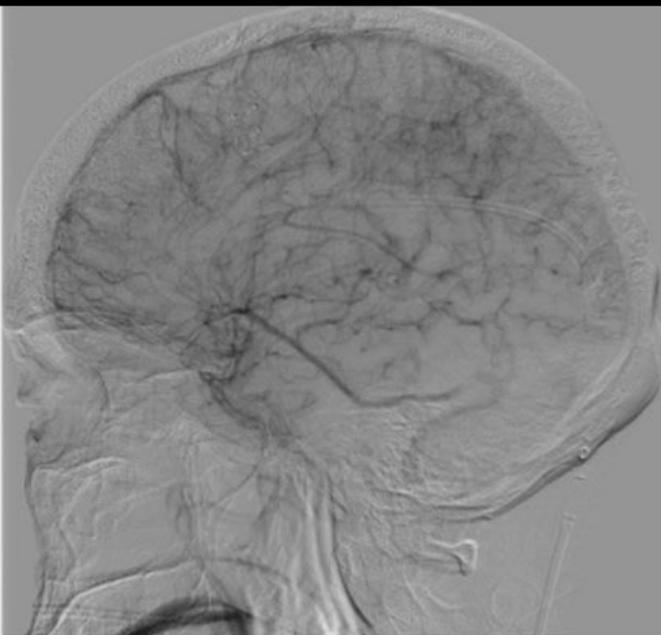

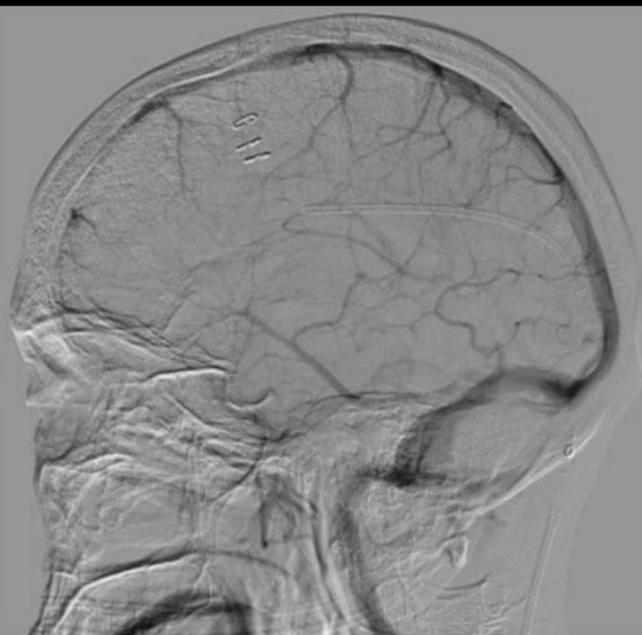

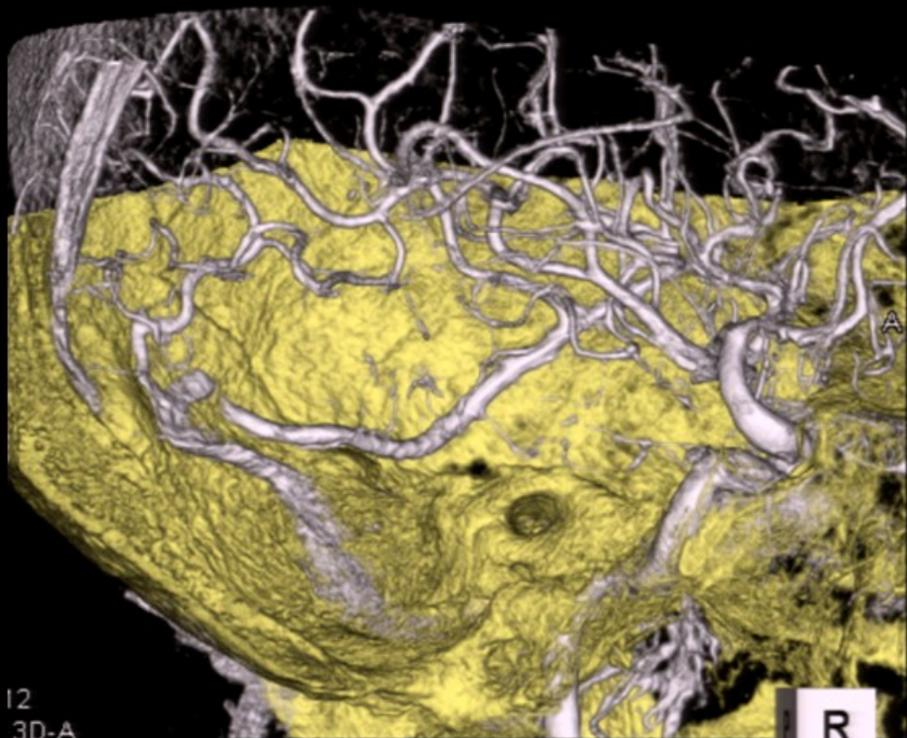

12
3D-A
105.0
10

F

R



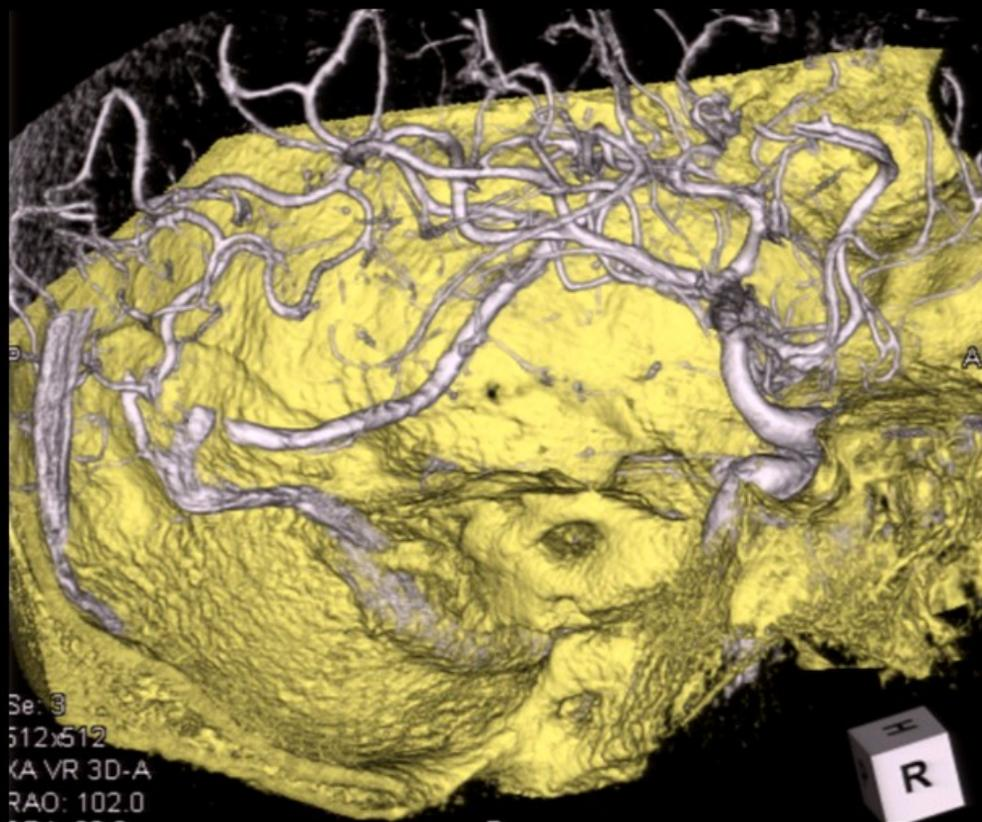

Se: 3
512x512
KA VR 3D-A
RAO: 102.0

R